

# Ultrastructural analysis of uninstrumented root canal areas following various irrigation regimens

Radomir Barac<sup>1</sup>, Jelena Popović<sup>1</sup>, Slavoljub Živković<sup>2</sup>, Aleksandar Mitić<sup>1</sup>, Marija Nikolić<sup>1</sup>, Jovanka Gašić<sup>1</sup>

<sup>1</sup>Department of Dental Diseases and Endodontics, Dental Clinic, School of Medicine, University of Niš, Niš, Serbia;

<sup>2</sup>Department of Restorative Odontology and Endodontics, School of Dental Medicine, University of Belgrade, Belgrade, Serbia

## SUMMARY

**Introduction** During endodontic treatment smaller or larger areas of root canal wall remain non-instrumented. This can affect prognosis of endodontic treatment as some bacteria may be left behind. The purpose of this study was to evaluate the morphology of non-instrumented areas of the root canal wall using scanning-electron-microscopy (SEM) after completed instrumentation and various irrigation regimens.

**Materials and Methods** Eighteen single-rooted extracted teeth were divided into the six groups. One tooth in each group represented a control sample. In all samples only one half of the canal was instrumented using ISO 40 hand files. Control samples were subjected to an irrigation protocols without instrumentation. Irrigants used were physiological saline, 3% sodium hypochlorite and 15% of ethylene-diamine-tetra-acetate. Irrigation protocol included using each of these irrigants alone, or a combination of NaOCl and EDTA, as well as their combination with final irrigation using NaOCl or chlorhexidine. Then after, roots were sectioned longitudinally and prepared for SEM.

**Results** Saline irrigation left pulpal debris on uninstrumented areas of the canal wall. Irrigation with 3% NaOCl left behind canal wall with different forms of calcospherites. However, after EDTA irrigation dentin appeared as an undulating surface with open tubules without a smear layer. The combination of NaOCl and EDTA showed remnants of calcospherites and open slightly widened dentinal tubules. Final irrigation with NaOCl on the uninstrumented areas showed enlarged dentinal tubules along with dentinal erosion, while after final irrigation with CHX clean dentin and open dentinal tubules without smear layer were noted.

**Conclusion** From the morphological point of view, the most favorable effect of irrigation on both uninstrumented and instrumented canal walls was achieved after irrigation with NaOCl and EDTA or NaOCl, EDTA and chlorhexidine as the final irrigant.

**Keywords:** root canal instrumentation; uninstrumented root canal areas; root canal irrigation; SEM

## INTRODUCTION

One of the basic preconditions for successful endodontic treatment is adequate instrumentation of the root canal. However, satisfactory instrumentation and irrigation is difficult to achieve due to the very specific and complex root canal morphology, as well as limited effect of instruments [1]. Morphological variations of the root canal system and inability of endodontic instruments to reach all parts of root canal wall make cleaning of complete root canal practically impossible [1, 2]. Micro-computerized tomography has confirmed that some areas of root canal walls remain untouched after instrumentation [3-6]. These areas may contain bacteria and compromise endodontic treatment [7]. In addition, the presence of smear layer and debris as a result of instrumentation is significant clinical problem [2, 8]. This layer often contains bacteria and blocks dentinal tubules, which significantly decrease the effect of used irrigant affecting the quality of obturation and the outcome of endodontic treatment [8, 9].

Due to limited effectiveness of endodontic instruments in root canal cleaning, it is necessary to use appropriate chemical agents during and after instrumentation. Their role is to eliminate and reduce any remaining microorganisms as well as remove smear layer [8-10]. Even though there is no general consensus about removing smear layer immediately before obturation, most endodontists agree that if it is not removed, it could disintegrate and lead to microleakage due to the low quality of the bond strength between the sealer and root canal walls [9, 10].

The aim of this study was to use a SEM analysis to evaluate the morphology of uninstrumented areas of the root canal walls following mechanical instrumentation and application of various irrigation regimens.

## MATERIALS AND METHODS

The material used in this research included 18 freshly extracted intact human maxillary single-rooted teeth without

any visible damage (root caries, cracks, internal or external resorption, etc.). According to the irrigation regimens, all teeth were divided into six groups, with one tooth in each group representing a control specimen. The teeth samples were kept for eight hours in 0.5% NaOCl solution to facilitate removal of organic debris. After rinsing teeth under running water, they were immersed in saline solution and refrigerated until the beginning of the experiment.

Prior to canal instrumentation, using a diamond disc, longitudinal grooves were created on the facial and lingual surfaces of the root, without penetrating it, in order to facilitate the fracture. The crowns were amputated and discarded, while the remaining debris was removed using running water. Following pulp extirpation, one tooth from each group (two control samples) underwent different irrigation regimens only without previous instrumentation. All root canals were checked for patency and working length was determined by shortening the distance to the anatomical foramen by 1 mm. The apex was sealed with a pink wax piece.

The root canals of experimental teeth were instrumented using the *step back* technique to the instrument size 40 (NiTi files I-FLEX, IMD, USA). Only one half of each root canal, either the facial or the lingual half, was particularly marked and instrumented [11]. During the instrumenta-

tion, care was taken that endodontic instruments did not come in contact with the opposing side of the canal wall that represented the "uninstrumented" half. The control sample from each group was used for comparison of uninstrumented areas of the canal with the uninstrumented main root canal following identical irrigation regimens. The amount of the irrigant used for each irrigation regimen was identical and carefully controlled, and the total time of chemomechanical preparation was 10 min.

The following irrigation regimens were used: (I) saline; (II) 3% sodium hypochlorite (NaOCl-*Parcan, Septodont*); (III) 15% Ethylene diaminetetraacetic acid (EDTA - *Largal Ultra, Septodont*); (IV) combination of 3% NaOCl+15% EDTA; (V) combination of 3% NaOCl+15% EDTA and 3% NaOCl as the final irrigant; (VI) combination of 3% NaOCl+15% EDTA and 2% chlorhexidine (*R4, Septodont*) as the final irrigant (Table 1).

Applying mild pressure and using a spatula, the samples were fractured in half (so that a total of 36 samples were obtained) and placed in open Petri dishes to dry at the room temperature. After 24 hours, they were attached to cylindrical tooth carriers using a fixing agent (*Dotite paint xc 12 Carbon JEOL, Tokyo, Japan*), gold sputtered (using a *JFC 1100E Ion Sputter JEOL*) and analyzed using scanning electron microscopy (*SEM, JEOL-JSM-5300*).

**Table 1.** Irrigants and irrigation regimens of the experimental and control samples

**Tabela 1.** Irigacioni rastvori i protokol irigacije eksperimentalnih i kontrolnih uzoraka

Groups Grupe	Irrigants Irigacioni rastvori	Irrigation regimen of the experimental samples (uninstrumented areas in uninstrumented canals)* Irigacioni protokol eksperimentalnih uzoraka (neinstrumentisane površine u instrumentisanim kanalima)*	Irrigation regimen of the control samples (uninstrumented canals)* Irigacioni protokol kontrolnih uzoraka (neinstrumentisani kanali)*
I	Saline solution	Irrigation using 3 ml saline solution after pulp extirpation and after each endodontic instrument Irigacija sa 3 ml fiziološkog rastvora posle ekstirpacije pulpe i posle svakog endodontskog instrumenta	Irrigation using 3 ml saline solution following pulp extirpation Irigacija sa 3 ml fiziološkog rastvora posle ekstirpacije pulpe
II	3% NaOCl ( <i>Parcan, Septodont</i> )	Irrigation using 3 ml NaOCl following pulp extirpation and after each endodontic instrument Irigacija sa 3 ml NaOCl posle ekstirpacije pulpe i posle svakog endodontskog instrumenta	Irrigation using 3 ml NaOCl following pulp extirpation Irigacija sa 3 ml NaOCl posle ekstirpacije pulpe
III	15% EDTA ( <i>Largal Ultra, Septodont</i> )	Irrigation using 3 ml saline solution following pulp extirpation and after each endodontic instrument, final irrigation with 3 ml EDTA for 60 seconds Irigacija sa 3 ml fiziološkog rastvora posle ekstirpacije pulpe i posle svakog endodontskog instrumenta; završno ispiranje sa 3 ml EDTA u trajanju od 60 sekundi	Irrigation using 3 ml saline solution following pulp extirpation, final irrigation using 3 ml EDTA for 60 seconds Irigacija sa 3 ml fiziološki rastvora posle ekstirpacije pulpe; završno ispiranje sa 3 ml EDTA u trajanju od 60 sekundi
IV	3% NaOCl ( <i>Parcan, Septodont</i> ) + 15% EDTA ( <i>Largal Ultra, Septodont</i> )	Irrigation using 3 ml NaOCl following pulp extirpation and after each endodontic instrument; final irrigation using 3 ml EDTA for 60 seconds Irigacija sa 3 ml NaOCl posle ekstirpacije pulpe i posle svakog endodontskog instrumenta; završno ispiranje sa 3 ml EDTA u trajanju od 60 sekundi	Irrigation using 3 ml NaOCl following pulp extirpation; final irrigation using 3 ml EDTA for 60 seconds Irigacija sa 3 ml NaOCl posle ekstirpacije pulpe; završno ispiranje sa 3 ml EDTA u trajanju od 60 sekundi
V	3% NaOCl+15% EDTA and 3% NaOCl as the final irrigant / kao završni irigans	Irrigation using 3 ml NaOCl following pulp extirpation and after each endodontic instrument; flushing using 3 ml EDTA for 60 seconds, final irrigation using 3 ml NaOCl for 3 min. Irigacija sa 3 ml NaOCl posle ekstirpacije pulpe i posle svakog endodontskog instrumenta; ispiranje sa 3 ml EDTA u trajanju od 60 sekundi, završno ispiranje sa 3 ml NaOCl u trajanju od 3 min.	Irrigation using 3 ml NaOCl following pulp extirpation; flushing using 3 ml EDTA for 60 seconds, final irrigation using 3 ml NaOCl for 3 min. Irigacija sa 3 ml NaOCl posle ekstirpacije pulpe; ispiranje sa 3 ml EDTA u trajanju od 60 sekundi, završno ispiranje sa 3 ml NaOCl u trajanju od 3 min.
VI	3% NaOCl+15% EDTA and 2% chlorhexidine ( <i>R4, Septodont</i> ) as the final irrigant / kao završni irigans	Irrigation using 3 ml NaOCl following pulp extirpation and each endodontic instrument; flushing using 3 ml EDTA for a period of 60 seconds, final irrigation using 3 ml CHX for 3 min. Irigacija sa 3 ml NaOCl posle ekstirpacije pulpe i posle svakog endodontskog instrumenta; ispiranje sa 3 ml EDTA u trajanju od 60 sekundi, završno ispiranje sa 3 ml CHX u trajanju od 3 min.	Irrigation using 3 ml NaOCl following pulp extirpation; flushing using 3 ml EDTA for 60 seconds, final irrigation using 3 ml CHX for 3 min. Irigacija sa 3 ml NaOCl posle ekstirpacije pulpe; ispiranje sa 3 ml EDTA u trajanju od 60 sekundi, završno ispiranje sa 3 ml CHX u trajanju od 3 min.

\*At the end of all the irrigation regimens, as well as after irrigation with each tested irrigant, sterile water was used [11] in the amount of 3 ml, and canal was dried with sterile paper points prior to the use of the following instrument/irrigant.

\* Kod svih irigacionih protokola je na kraju, kao i posle irigacije sa svakim testiranim irigansom, korišćena sterilna voda [11] u količini od 3 ml, a kanal je sušen papirnatim poenima pre korišćenja sledećeg instrumenta/irigansa.

**Table 2.** SEM analysis of uninstrumented and instrumented areas in the root canal after different irrigation protocols  
**Tabela 2.** SEM opis neinstrumentisanih i instrumentisanih površina u kanalu korena posle različitih irigacionih protokola

Groups Grupe	Irrigants Irigacioni rastvori	Uninstrumented areas in uninstrumented canals Neinstrumentisane površine u instrumentisanim kanalima	Instrumented canals Instrumentisani kanali
I	Saline solution Fiziološki rastvor	Amorphous layer of residual pulpal components found, along with predentin and pulpal debris, tubules barely visible Prisutan amorfnj sloj zaostalih komponentata pulpe, predentin i pulpni debris, kanalici se jedva uočavaju	Smear layer and dentin debris, tubules not visible at all. Razmazni sloj i dentinski debris, kanalici se uopšte ne uočavaju
II	NaOCl	Absence of predentin and pulpal debris (pulpal remnants), presence of dome-shaped and ridge-shaped calcospherites, noted orifices of the tubules, rough surface of calcospherites. Odsutan predentin i pulpni debris (pulpni ostaci), prisutni kupolasti i grebenasti kalciferiti, uočavaju se otvori kanalica, površina kalciferita gruba	Flat surface of dentin wall, smear layer and dentin debris present, some orifices of dentinal tubules visible Ravna površina dentinskog zida, prisutan razmazni sloj i dentinski debris, nazire se po neki otvor dentinskih kanalica
III	EDTA	There are no calcospherites, pulpal debris was found, dentin present as an undulating surface, open tubules Ne uočavaju se kalciferiti, nađeni delovi pulpnog debrisa, talasasta površina dentinskog zida, otvoreni tubuli	Flat surface of the dentin wall, removed smear layer, debris present Ravna površina dentinskog zida, uklonjen razmazni sloj, prisutan debris
IV	NaOCl + EDTA	Reduced calcospherites with smooth surface. No predentin and pulpal debris, open tubules, slightly wider, clearly visible. Smanjeni kalciferiti sa glatkom površinom. Odsutan predentin i pulpni ostaci, kanalici otvoreni, blago prošireni, jasno uočljivi	Flat surface of dentin, removed smear layer and dentin debris, tubules wide open Ravna površina dentinskog zida, uklonjen razmazni sloj i dentinski debris, kanalici široko otvoreni
V	NaOCl + EDTA + NaOCl	Greater reduction of calcospherites in comparison to previous irrigation regimen (V). No predentin and pulpal debris. Tubules wide open, significantly enlarged, excessive erosion of intertubular dentin Veća redukcija kalciferita u odnosu na prethodni irigacioni protokol (V). Odsutni predentin i pulpni ostaci. Kanalici široko otvoreni, znatno uvećani, izrazita erozija intertubularnog dentina	Flat surface of dentin wall, removed smear layer and dentin debris, tubular orifices, openings enlarged, excessive erosion of intertubular and peritubular dentin Ravna površina dentinskog zida, uklonjen razmazni sloj i dentinski debris, otvori kanalica uvećani, izrazita erozija intertubularnog i peritubularnog dentina
VI	NaOCl + EDTA + CHX	Calcospherites reduction. Absence of predentin and pulpal remnants, open tubules clearly visible, intertubular dentin preserved. No difference compared to irrigation regimen IV Redukcija kalciferita. Odsutni predentin i ostaci pulpe, kanalici otvoreni, jasno uočljivi intertubularni dentin očuvan. Nije uočena razlika u odnosu na irigacioni protokol IV	Flat surface of dentin wall, removed smear layer and dentin debris, open dentinal tubules, intertubular dentin preserved Ravna površina dentinskog zida sa uklonjenim razmaznim slojem i dentinskim debrisom, otvoreni dentinski kanalici, intertubularni dentin očuvan

## RESULTS

After irrigation with saline pulpal debris covering dentin of uninstrumented areas of the canal was noticed. Irrigation with 3% NaOCl left behind dentin with different forms of calcospherites. When EDTA was used alone for irrigation dentin was present as an undulating surface and open tubules without a smear layer were visible. Combination of NaOCl and EDTA for irrigation left remnants of calcospherites and open and slightly widened dentinal tubules. If NaOCl was used as the final irrigant (after NaOCl and EDTA) enlarged dentinal tubules were noted along with dentinal erosion, while if the final irrigant was CHX, clean dentin and open dentinal tubules without smear layer were noted.

SEM findings on uninstrumented and instrumented areas are shown in Table 2 and Figures 1-7. Wall morphology of uninstrumented areas in instrumented root canals did not show any differences compared to the morphology of uninstrumented canals (control samples) following all irrigation regimens.

## DISCUSSION

The aim of this study was to analyze the morphology of uninstrumented areas of the root canal walls after canal

instrumentation using SEM. Several studies used micro-computerized tomography to determine the presence of uninstrumented surfaces in the main root canal by calculating the area that remains intact after instrumentation (canal volume before and after instrumentation, distance between canal surface before and after instrumentation in  $\mu\text{m}$ , the size of a specific area, the width of the canal, taper, etc.) [3-6]. On the other hand, SEM analysis allows visualization of root canal walls, their cleanliness, dentinal tubules covered with smear layer, as well as complete dentin morphology at ultrastructural level [13-15].

In the current study the control samples included uninstrumented canals after performed irrigation regimens. That way it was possible to compare the morphology of uninstrumented canals with uninstrumented surfaces of instrumented canals. According to Peters et al. after biomechanical instrumentation, both hand or rotary, approximately 35% of the canal wall remains untouched by the instruments [16]. In addition, other studies have also confirmed the presence of uninstrumented surfaces, especially in the apical third of the root canal, where any irregularities on canal walls (grooves and depressions) prevent contact between the wall and instrument [17, 18]. Endodontic instruments are mostly designed to fit into the conical root configuration, which leaves untreated regions in oval and flat canals [16]. Beside complex canal morphology [19], limitation of instrumentation techniques



**Figure 1.** Saline solution. a) uninstrumented area – remnants of pulpal components, parts of odontoblasts, noticeable elongated dentinal tubules; b) instrumented area with a tree-bark model of smear layer which appears in both hand and rotary root canal instrumentation [9].

**Slika 1.** Fiziološki rastvor. a) neinstrumentisana površina – zaostale komponente pulpe, delovi odontoblasta, uočljivi uzdužno presečeni dentinski kanalići; b) instrumentisana površina sa tree-bark modelom razmaznog sloja koji se pojavljuje i kod ručne i kod mašinske obrade kanala korena [12].



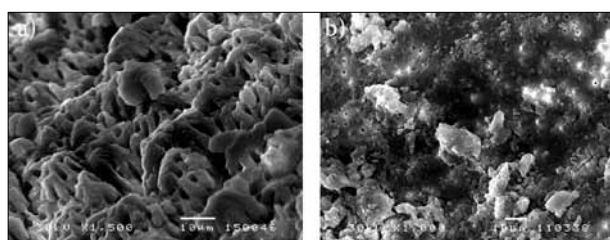

**Figure 2.** NaOCl. a) uninstrumented area – dome-shaped calcospherites with a grainy, uneven surface; b) instrumented area – smear layer covers dentin, with barely visible tubular orifices

**Slika 2.** NaOCl. a) neinstrumentisana površina – kupolasti kalcisferiti sa sitno zrnastom, neravnom površinom; b) instrumentisana površina – razmazni sloj pokriva dentinsku površinu, jedva uočljivi otvori dentinskih kanalića



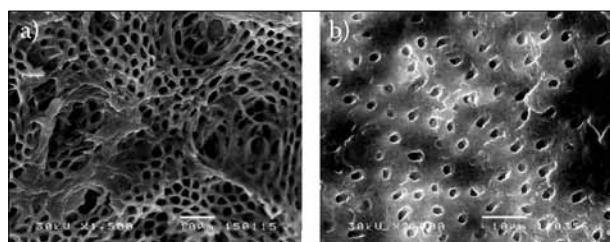

**Figure 3.** EDTA. a) uninstrumented area – groovy surface of dentin with no calcospherites; b) instrumented area – removed smear layer, but with presence of debris

**Slika 3.** EDTA. a) neinstrumentisana površina – talasasta površina dentina bez kalcisferita; b) instrumentisana površina – uklonjen razmazni sloj, ali prisutan debris



**Figure 4.** NaOCl + EDTA. a) uninstrumented area – a reduction in calcospherites, no organic debris; b) instrumented area – root canal wall with removed debris and smear layer

**Slika 4.** NaOCl + EDTA. a) neinstrumentisana površina – redukcija kalcisferita, nema organskog debrisa; b) instrumentisana površina – zid kanala korena sa uklonjenim debrisom i razmaznim slojem



**Figure 5.** NaOCl + EDTA + NaOCl. a) uninstrumented area – pronounced reduction in calcospherites with a funnel-like widening on dentinal tubules, no organic debris; b) instrumented area – root canal wall with removed debris and smear layer, but with intratubular dentin which has worn away. Dentin erosion in some areas connects two or more orifices of the dentin tubules.

**Slika 5.** NaOCl + EDTA + NaOCl. a) neinstrumentisana površina – izrazita redukcija kalcisferita sa levkasto proširenim dentinskim kanalićima, odsutan organski debris; b) instrumentisana površina – zid kanala korena sa uklonjenim debrisom i razmaznim slojem, ali i sa istanjenim intratubularnim dentinom. Dentinska erozija na nekim mestima spaja dva ili više otvora dentinskih kanalića.



**Figure 6.** NaOCl + EDTA + CHX. a) uninstrumented area – moderately reduced calcospherites, some of which have retained their dome-shaped form; b) instrumented area – root canal wall with removed debris and smear layer, no erosion of intratubular and peritubular dentin.

**Slika 6.** NaOCl + EDTA + CHX. a) neinstrumentisana površina – umereno redukovni kalcisferiti, pojedini su zadržali kupolasti oblik; b) instrumentisana površina – zid kanala korena sa uklonjenim debrisom i razmaznim slojem, nema erozije intratubularnog i peritubularnog dentina.



**Figure 7.** a) The darker areas on the micrography represent instrumented surfaces; b) An ultrastructural appearance of the uninstrumented root canal following irrigation using NaOCl solution, magnified at 350x. On dentin walls dome-shaped and ridge-shaped calcospherites are noted.

**Slika 7.** a) tamna polja na mikrografiji predstavljaju instrumentisane površine; b) ultrastrukturni izgled neinstrumentisanog kanala korena posle irigacije sa NaOCl na uvećanju 350x. Na dentinskim zidovima se uočavaju kupolasti i grebenasti kalcisferiti.

[20], instrument taper [21] or file alloy properties [22] add to impossibility to instrument all canal walls.

In the current study we assumed that uninstrumented surfaces in the main root canal actually exist, which is why biomechanical instrumentation was performed with the intention of leaving half of the root canal uninstrumented. On the other hand, instrumented areas of the root canal showed surfaces with expected morphology and more-less

clean wall surfaces following certain irrigation regimens as reported in other studies [13-15]. In our study we analyzed only the coronal and middle third of the canal, while the apical third was excluded due to its complexity and possible presence of a smear layer even after irrigation that could influence the interpretation of obtained results.

Uninstrumented areas of the canal were difficult to notice prior to irrigation with NaOCl that removed organic debris and exposed conical and wedge-shaped calcospherites. Structures that were found on uninstrumented areas included pulpal tissue remnants, odontoblastic extensions, but no smear layer was found. In the current study 3% NaOCl solution was used and completely removed organic debris. In studies where canals were irrigated with 0.5% NaOCl solution, dentin of uninstrumented areas was not completely cleaned of organic debris [23].

According to the findings of many studies, NaOCl irrigation is exceptionally important because it dissolves organic tissue very efficiently. Even though it has an inadequate surface tension and cannot reach narrow canals, NaOCl can effectively clean uninstrumented areas of the main canal that consist of predentin, necrotic pulpal tissue and a bacterial biofilm [7, 24].

Following irrigation regimens IV, V, and VI (NaOCl+EDTA; NaOCl+EDTA+NaOCl; NaOCl+EDTA+CHX) uninstrumented surfaces showed more or less reduced calcospherites that was also confirmed in other studies. However, some studies have not found calcospherites after the same irrigation regimens [11, 18].

In the current study, following irrigation regimen V (NaOCl+EDTA+NaOCl), erosion of intertubular and peritubular dentin occurred on both uninstrumented and instrumented surfaces. Most likely NaOCl was not able to prevent demineralizing effect of EDTA on peritubular and intertubular dentin due to its slow degradation [25]. In addition, there was an interaction between EDTA and NaOCl that manifested in sudden decrease in the amount of free chlorine causing loss of NaOCl activity and inability to dissolve soft tissue within the canal [26]. In our study no organic debris was noted after this irrigation regimen, but many authors do not recommend the use of NaOCl as the final irrigant (after EDTA) due to possible dentinal erosion [25, 27].

The literature reports interaction between irrigants that can be manifested as mutual inactivation, coloring of dentin or creation of harmful precipitation [28-30]. Therefore, flushing canals with sterile water between each irrigant is recommended, as well as drying the canal prior to introduction of a new irrigant [26, 29]. In the current study, these recommendations were followed in order to prevent any unwanted interactions between the irrigants and obtain desired result [11].

Following irrigation regimen VI (NaOCl+EDTA+CHX) no dentinal erosion was noted. According to the literature, when EDTA and CHX come into contact EDTA anion is neutralized with CHX cation and there is no further reduction in dentin [30]. In addition, antimicrobial effect of CHX against *Enterococcus faecalis* and *Candida albicans* as well as its substantivity (prolonged effect) support its use as the final irrigant in endodontic treatment [24].

## CONCLUSION

Taking into consideration limitations of all *in vitro* studies, the following can be concluded:

The morphology of uninstrumented areas of main root canal is similar to the morphology of those parts of the canal endodontic instruments cannot reach (narrowings, lateral canals, anastomosis, invagination of the root canal, etc.).

The presence of uninstrumented areas in the root canal during endodontic instrumentation is inevitable due to the complex morphology of the canals and indicates the importance of irrigants use during instrumentation.

Even though this was not the primary aim of this study, the most favorable effect of irrigation (including instrumented and uninstrumented areas of the canal) was noted following the irrigation regimen: NaOCl+EDTA, or even better using NaOCl+EDTA+CHX as the final irrigant.

## REFERENCES

- Rudde CJ. Cleaning and shaping root canal system. In: Cohen S, Burns RC, editors. Pathway of the pulp. 8th ed. St.Louis: Mosby; 2002. p. 231-91.
- Violish DR, Chandler NP. The smear layer in endodontics - a review. *Int Endod J.* 2010; 43:2-15. [DOI: 10.1111/j.1365-2591.2009.01627.x] [PMID: 20002799]
- Li KZ, Gao Y, Zhang R, Hu T, Guo B. The effect of a manual instrumentation technique on five types of premolar root canal geometry assessed by microcomputed tomography and three-dimensional reconstruction. *BMC Med Imaging.* 2011; 15:11-4. [DOI: 10.1186/1471-2342-11-14] [PMID: 21676233]
- Markvart M, Darvann TA, Larsen P, Dalstra M, Kreiborg S, Bjørndal L. Micro-CT analyses of apical enlargement and molar root canal complexity. *Int Endod J.* 2012; 45:273-81. [DOI: 10.1111/j.1365-2591.2011.01972.x] [PMID: 22044111]
- Elsherief SM, Zavet MK, Hamounda IM. Cone-beam computed tomography analysis of curved root canals after mechanical preparation with three nickel-titanium rotary instruments. *J Biomed Res.* 2013; 27:326-35. [DOI: 10.7555/JBR.27.20130008] [PMID: 23885273]
- Zhao D, Shen Y, Peng B, Haapasalo M. Root canal preparation of mandibular molars with 3 nickel-titanium rotary instruments: a micro-computed tomographic study. *J Endod.* 2014; 40:1860-4. [DOI: 10.1016/j.joen.2014.06.023] [PMID: 25205262]
- Haapasalo M, Shen Y, Qian W, Gao Y. Irrigation in endodontics. *Dental Clin North Am.* 2010; 54:291-312. [DOI: 10.1016/j.cden.2009.12.001] [PMID: 20433979]
- Torabinejad M, Handysides R, Khademi AA, Bakland LK. Clinical implications of the smear layer in endodontics: a review. *Oral Surg Oral Med Oral Pathol Oral Radiol Endod.* 2002; 94:658-66. [DOI: 10.1067/moe.2002.128962] [PMID: 12464887]
- Silva PV, Guedes DF, Nakadi FV, Pecora JD, Cruz-Filho AM. Chitosan: a new solution for removal of smear layer after root canal instrumentation. *Int Endod J.* 2013; 46:332-8. [DOI: 10.1111/j.1365-2591.2012.02119.x] [PMID: 22970844]
- Peters OA. Current challenges and concepts in the preparation of root canal systems: a review. *J Endod.* 2004; 30:559-67. [DOI: 10.1097/01.DON.0000129039.59003.9D] [PMID: 15273636]
- Braumgartner JC, Mader CL. A scanning electron microscopic evaluation of four root canal irrigation regimens. *J Endod.* 1987; 13:147-57. [DOI: 10.1016/S0099-2399(87)80132-2] [PMID: 3106553]
- Prati C, Foschi F, Nucci C, Lucio, Montebugnoli L, Marchionni S. Appearance of the root canal walls after preparation with NiTi rotary instruments: A comparative SEM Investigation. *Clinic Oral Invest.* 2004; 8:102-10. [DOI: 10.1007/s00784-004-0253-8] [PMID: 14760541]

13. Rodig T, Dollmann S, Konietzschke F, Drebenstedt S, Hulsmann M. Effectiveness of different irrigant agitation techniques on debris and smear layer removal in curved root canals: a scanning electron microscopy study. *J Endod.* 2010; 36:1983-7. [DOI: 10.1016/j.joen.2010.08.056] [PMID: 21092817]
14. Akyuz Ekim SN, Erdemir A. Comparison of different irrigation activation techniques on smear layer removal: An in vitro study. *Microsc Res Tech.* 2015; 78:230-9. [DOI: 10.1002/jemt.22466] [PMID: 25582378]
15. Mendonca DH, Colucci V, Rached-Junior FJ, Miranda CE, Silva-Souza YT, Silva SR. Effects of various irrigation/aspiration protocols on cleaning of flattened root canals. *Braz Oral Res.* 2015; 29:1-9. [DOI: 10.1590/1807-3107BOR-2015.vol29.0082] [PMID: 26154369]
16. Peters OA, Schenberger K, Laib A. Effects of four Ni-Ti preparation techniques on root canal geometry assessed by micro computed tomography. *Int Endod J.* 2001; 34:221-30. [DOI: 10.1046/j.1365-2591.2001.00373.x] [PMID: 12193268]
17. Schafer E, Schlingemann R. Efficiency of rotary nickel titanium K3 instruments compared with stainless steel hand K-Flexofile. Part 2. Cleaning effectiveness and shaping ability in severely curved root canals of extracted teeth. *Int Endod J.* 2003; 36:208-17. [DOI: 10.1046/j.1365-2591.2003.00644.x] [PMID: 12657147]
18. Foschi F, Nucci C, Montebugnoli L, Marchionni S, Breschi L, Malagnino VA, Pratti C. SEM evaluation of canal wall dentine following use of Mtwo and ProTaper NiTi rotary instruments. *Int Endod J.* 2004; 37:832-9. [DOI: 10.1111/j.1365-2591.2004.00887.x] [PMID: 15548274]
19. de Oliveira MA, Venancio JF, Pereira AG, Raposo LH, Biffi JC. Critical instrumentation area: influence of root canal anatomy on the endodontic preparation. *Braz Dent J.* 2014; 25:232-6. [DOI: 10.1590/0103-6440201300013] [PMID: 25252259]
20. Wu MK, Wesselink PR. A primary observation on the preparation and obturation of oval canals. *Int Endod J.* 2001; 34:137-41. [DOI: 10.1046/j.1365-2591.2001.00361.x] [PMID: 11307262]
21. Elayouti A, Chu AL, Kimionis I, Klein C, Weiger R, Lost C. Efficacy of rotary instruments with greater taper in preparing oval root canals. *Int Endod J.* 2008; 41:1088-1092. [DOI: 10.1111/j.1365-2591.2008.01475.x] [PMID: 19133098]
22. Grande NM, Plotino G, Butti A, Messina F, Pameijer CH, Somma F. Cross-sectional analysis of root canals prepared with NiTi rotary instruments and stainless steel reciprocating files. *Oral Surg Oral Med Oral Pathol Oral Radiol Endod.* 2007; 103:120-126. [DOI: 10.1016/j.tripleo.2005.12.002] [PMID: 17178505]
23. Baumgartner JC, Cuenin PR. Efficacy of several concentrations of sodium hypochlorite for root canal irrigation. *J Endod.* 1992; 18:605-12. [DOI: 10.1016/S0099/(06)81331-2] [PMID: 1298800]
24. Zehnder M. Root canal irrigants. *J Endod.* 2006; 32:389-98. [DOI: 10.1016/j.joen.2005.09.014] [PMID: 16631834]
25. Grande NM, Plotino G, Falanga A, Pomponi M, Somma F. Interaction between EDTA and sodium hypochlorite: a nuclear magnetic resonance analysis. *J Endod.* 2006; 32:460-464. [DOI: 10.1016/j.joen.2005.08.007] [PMID: 16631849]
26. Clarkson RM, Podlich HM, Moule AJ. Influence of ethylene diamine tetra acetic acid on the active chlorine content of sodium hypochlorite solutions when mixed in various proportions. *J Endod.* 2011; 37:538-543. [DOI: 10.1016/j.joen.2011.01.018] [PMID: 21419305]
27. Qian W, Shen Y, Haapasalo M. Quantitative analysis of the effect of irrigant solution sequences on dentin erosion. *J Endod.* 2011; 37:1437-41. [DOI: 10.1016/j.joen.2011.06.005] [PMID: 21924198]
28. Gasic J, Popovic J, Zivkovic S, Petrovic A, Barac R, Nikolić M. Ultrastructural analysis of the root canal walls after simultaneous irrigation of different sodium hypochlorite concentration and 0.2% chlorhexidine gluconate. *Microsc Res Tech.* 2012; 75:1099-103. [DOI: 10.1002/jemt.22036] [PMID: 22419366]
29. Rossi-Fedele G, Dogramaci EJ, Guastalli AR, Steier L, de Figueiredo JA. Antagonistic interactions between sodium hypochlorite, chlorhexidine, EDTA, and citric acid. *J Endod.* 2012; 38:426-31. [DOI: 10.1016/j.joen.2012.01.006] [PMID: 22414823]
30. Rasimick BJ, Nekich M, Hladek M, Musikant BL, Deutsch AS. Interaction between chlorhexidine digluconate and EDTA. *J Endod.* 2008; 34:1521-23. [DOI: 10.1016/j.joen.2008.08.039] [PMID: 19026886]

---

Received: 03.02.2016 • Accepted: 20.04.2016

# Ultrastrukturalna analiza neinstrumentisanih površina u kanalu korena posle različitih irigacionih protokola

Radomir Barac<sup>1</sup>, Jelena Popović<sup>1</sup>, Slavoljub Živković<sup>2</sup>, Aleksandar Mitić<sup>1</sup>, Marija Nikolić<sup>1</sup>, Jovanka Gašić<sup>1</sup>

<sup>1</sup>Odeljenje za bolesti zuba i endodonciju, Klinika za stomatologiju, Medicinski fakultet, Univerzitet u Nišu, Niš, Srbija;

<sup>2</sup>Klinika za bolesti zuba i endodonciju, Stomatološki fakultet, Univerzitet u Beogradu, Beograd, Srbija

## KRATAK SADRŽAJ

**Uvod** Tokom endodontske terapije manje ili veće površine kanala korena zuba ostaju neinstrumentisane i mogu sadržavati bakterije, što može dovesti do neuspešnog ishoda. Cilj rada je bio da se skening-elektron-mikroskopskom (SEM) analizom proceni morfologija neinstrumentisanih delova zidova kanala posle instrumentacije i primene različitih irigacionih protokola.

**Materijal i metode rada** Osamnaest jednokorenih ekstrahovanih zuba je podeljeno u šest grupa. Jedan zub iz svake grupe je predstavljao kontrolni uzorak. Eksperimentalni uzorci su preparisani do instrumenta veličine ISO40. Kod svakog zuba je instrumentisana samo jedna polovina kanala. Kontrolni uzorci su podvrgnuti samo irigacionim protokolima bez preparacije. Osim fiziološkog rastvora, 3% natrijum-hipohlorita i 15% etilen-diamin-tetra-acetata, koji su primenjeni samostalno, eksperimentalni uzorci su irigirani i sa kombinacijom NaOCl i EDTA, kao i sa kombinacijom istih iriganasa, pri čemu je kao završni irigans korišćen ili NaOCl ili hlorheksidin. Korenovi su uzdužno presečeni i pripremljeni za SEM.

**Rezultati** Posle irigacije sa fiziološkim rastvorom u neinstrumentisanim delovima kanala uočen je dentin pokriven debrismom, posle irigacije sa NaOCl dentin sa različitim oblicima kalciferita. Posle irigacije sa EDTA uočena je talasasta površina dentinskog zida sa otvorenim tubulima bez razmaznog sloja. Irigacija kombinacijom NaOCl i EDTA je pokazala ostatke kalciferita i otvorene, blago proširene dentinske tubule. Završno ispiranje sa NaOCl na neinstrumentisanim delovima dentina pokazuje proširene dentinske tubule i eroziju dentina, a završno ispiranje sa CHX čist dentin i otvorene dentinske tubule bez razmaznog sloja.

**Zaključak** Sa morfološkog aspekta, najpovoljniji efekat irigacije (i kod instrumentisanih i kod neinstrumentisanih delova kanala) ustanovljen je posle irigacionih protokola sa: NaOCl i EDTA i NaOCl, EDTA i hlorheksidinom kao završnim irigansom.

**Ključne reči:** preparacija kanala; neinstrumentisane površine kanala; irigacija kanala; SEM

## UVOD

Jedan od osnovnih preduslova za uspeh endodontskog lečenja je adekvatna preparacija kanala korena zuba. Međutim, instrumentaciju i irigaciju je uglavnom teško realizovati zbog vrlo specifične i kompleksne kanalne morfologije, ali i ograničenog efekta instrumenata u nepristupačnom i ograničenom prostoru [1].

Morfološke varijacije kanalnog sistema i nemogućnost endodontskog instrumenta da dopre do svih delova zidova kanala korena potpuno čišćenje kanala čine praktično nemogućim [1, 2]. Nekoliko studija je primenom mikrokompjuterizovane tomografije potvrdilo da tokom preparacije kanala deo zidova ostaje potpuno neobrađen [3-6]. Na ovim nepristupačnim površinama zidova kanala mogu se zadržavati bakterije i time ugroziti i kompromitovati endodontsko lečenje [7].

Osim toga, i prisustvo razmaznog sloja i debrisa kao posledica instrumentacije i sečenja dentina predstavlja značajan klinički problem [2, 8]. Ovaj sloj često sadrži bakterije i blokira dentinske tubule, čime značajno umanjuje efekat sredstava za irigaciju, odnosno značajno utiče na kvalitet opturacije i ishod endodontskog lečenja [8, 9].

Zbog ograničene efikasnosti endodontskih instrumenata u čišćenju kanala neophodno je tokom i posle instrumentacije obavezno koristiti i odgovarajuća hemijska sredstva. Njihova uloga je u eliminaciji i redukciji zaostalih mikroorganizama, odnosno u efikasnom čišćenju kanalnog sistema, kao i rastvaranju i uklanjanju razmaznog sloja [8-10].

Iako ne postoji opšta saglasnost oko uklanjanja razmaznog sloja neposredno pre opturacije, najveći broj endodonata je saglasan da, ukoliko se on ne ukloni, vremenom može doći do njegove dezintegracije i povećanog kruničnog mikropropuštanja, usled slabijeg kvaliteta veze materijala za opturaciju sa zidovima kanala korena [9, 10].

Cilj ovog rada je bio da se SEM analizom proceni morfologija neinstrumentisanih delova zidova kanala korena posle mehaničke instrumentacije i primene različitih protokola za irigaciju.

## MATERIJAL I METODE RADA

Kao materijal u ovom istraživanju korišćeno je 18 sveže ekstrahovanih intaktnih jednokorenih humanih zuba bez vidljivih oštećenja (karijes korena, pukotine, unutrašnje ili spoljašnje resorpcije itd.). U odnosu na irigacioni protokol, svi zubi su podeljeni u šest grupa, pri čemu je po jedan zub iz svake predstavljao kontrolu. Uzorci zuba su čuvani osam časova u 0,5% NaOCl da bi se lakše uklonili ostaci organskog tkiva. Potom su čišćeni, ispirani tekućom vodom, potopljeni u fiziološki rastvor i čuvani u frižideru do početka eksperimenta.

Pre instrumentacije kanala pažljivo su dijaminskim diskom napravljeni žlebovi po uzdužnoj osovini korena (vestibularno i oralno), ali bez kontakta sa kanalom, kako bi se kasnije olakšalo razdvajanje polovina. Krunice zuba su uklonjene, a debris nastao prilikom presecanja je ispran u tekućoj vodi.

Posle uklanjanja sadržaja kanala pulp ekstirpatorima, po jedan zub (dva kontrolna uzorka) iz svake grupe je podvrgnut samo irigacionim protokolima bez prethodne preparacije.

Na korenovima ostalih zuba izvršena je provera prohodnosti, a radna dužina preparacije je određivana skraćivanjem za 1 mm od dužine endodontske igle kada vrh igle dosegne apeksni otvor. Apeks svakog uzorka zuba je potom zapečaćen kuglicom roze voska.

Korenovi eksperimentalnih zuba su preparisani *step back* tehnikom instrumentima do dijametra ISO40 (NiTi I-FLEX, IMD, USA). Posebno je obeležena i instrumentisana samo jedna polovina kanala korena (vestibularna ili oralna) [11]. Pri pre-

paraciji se vodilo računa da endodontski instrumenti ne dođu u kontakt sa drugim delom kanala koji je predstavljao „neinstrumentisanu“ polovinu kanala korena. Kontroloni uzorak iz svake grupe je služio za poređenje neinstrumentisanih delova kanala sa neinstrumentisanim kanalom korena posle identičnih irigacionih protokola.

Količina irigansa koja je korišćena sa svaki irigacioni protokol bila je identična i pažljivo kontrolisana, kao i ukupno vreme hemomehaničke obrade svakog kanala (10 min).

U eksperimentu je korišćeno šest protokola ispiranja: (I) samo fiziološki rastvor; (II) samo 3% natrijum-hipohlorit (NaOCl-*Parcan*, *Septodont*); (III) samo 15% etilen-diamin-tetraacetat (EDTA – *Largal Ultra*, *Septodont*); (IV) kombinacija 3% NaOCl+15% EDTA; (V) kombinacija 3% NaOCl+15% EDTA i 3% NaOCl kao završni irigans; (VI) kombinacija 3% NaOCl+15% EDTA i 2% hlorheksidin (*R4*, *Septodont*) kao završni irigans. (Tabela 1).

Uz blagi pritisak, uzorci su pomoću špatule podeljeni na polovine (tako je dobijeno 36 uzoraka) i stavljeni u otvorene Petrijeve šolje da bi se sušili na sobnoj temperaturi. Posle 24 časa uzorci su pričvršćeni za cilindrične nosače sredstvom za fiksiranje (*Dotite paint xc 12 Carbon JEOL*, *Tokyo, Japan*), naparavani tankim slojem zlata po površini (u uređaju *JFC 1100E Ion Sputter JEOL*) i analizirani skening elektronskim mikroskopom (SEM, *JEOL-JSM-5300*).

## REZULTATI

Dobijeni rezultati SEM analize su pokazali da je u neinstrumentisanim delovima kanala posle irigacije sa fiziološkim rastvorom uočen dentin pokriven pulpnim debrisom, posle irigacije sa 3% rastvorom NaOCl uočen dentin sa različitim oblicima kalcisferita, a posle irigacije sa EDTA uočena je talasasta površina dentinskog zida i otvoreni tubuli bez razmaznog sloja. Kada je korišćena kombinacija NaOCl i EDTA, uočeni su ostaci kalcisferita i otvoreni i blago prošireni dentinski tubuli. Kada je kao završni irigans korišćen NaOCl na neinstrumentisanim delovima dentina, uočeni su uvećani dentinski tubuli i erozija dentina, a kada je kao završni irigans korišćen CHX – čist dentin i otvoreni dentinski tubuli bez razmaznog sloja.

Rezultati SEM neinstrumentisanih i instrumentisanih površina su prikazani u tabeli 2 i na mikrografijama od 1 do 10.

Morfologija zidova neinstrumentisanih delova preparisanog kanala korena nije pokazivala razlike u odnosu na morfologiju neinstrumentisanih kanala (kontrolne uzorke) posle svih irigacionih protokola.

## DISKUSIJA

U ovom istraživanju je bio cilj da se SEM-om ispita morfologija neinstrumentisanih delova zidova kanala korena tokom obrade kanala. Nekoliko studija je metodom mikrokompjuterizovane tomografije ustanovilo prisustvo neinstrumentisanih polja u glavnom korenskom kanalu izračunavanjem površine koja ostaje netaknuta tokom tretmana (meren je volumen kanala pre i posle instrumentacije, rastojanje između površine kanala pre i posle preparacije u  $\mu\text{m}$ , površina određenog polja, debljina kanala, koničnost itd.) [3-6]. Za razliku od toga, SEM analizom je omo-

gućena bolja vizuelizacija kvaliteta čišćenja zidova kanala korena, pokrivenost dentinskih tubula razmaznim slojem, kao i kompletna morfologija dentina na ultrastrukturnom nivou [13-15].

Ovo istraživanje je koristilo kao kontrolne uzorke neinstrumentisane zidove kanala koji su predstavljali model ultrastrukture dentinskog zida posle određenih irigacionih protokola. Na ovaj način je bilo moguće porediti morfologiju neinstrumentisanih kanala sa neinstrumentisanim površinama preparisanih kanala. Prema Petersu i sar., u toku procesa širenja i oblikovanja, bilo mašinskim ili ručnim instrumentima, oko 35% površine kanala ostaje neinstrumentisano [16]. Takođe, i druge studije potvrđuju prisustvo neinstrumentisanih polja, naročito u apeksnoj trećini u kojoj nepravilnosti na zidovima kanala (žlebovi i udubljenja) sprečavaju kontakt između zida i instrumenata [17, 18]. Endodontski instrumenti su uglavnom dizajnirani tako da se uklupe u konusnu konfiguraciju korena, što ovalne ili spljoštene kanale ostavlja sa nepreparisanim poljima [16]. Drugi autori postojanje neinstrumentisanih regija opravdavaju pre svega kompleksnom kanalnom morfologijom [19], ograničenošću instrumentacionih tehnika [20], koničnošću instrumenata [21] ili osobinama legure od koje su izrađeni instrumenti [22].

U ovom istraživanju se pošlo od pretpostavke da neinstrumentisane površine u glavnom korenskom kanalu zaista postoje, zbog čega je mehanička instrumentacija urađena sa namerom da se polovina zida korenskog kanala ostavi bez mehaničke obrade. S druge strane, instrumentisani delovi u kanalu korena su pokazali površinu sa očekivanom morfologijom manje ili više čistih zidova posle određenih irigacionih protokola, kako je objavljeno i u drugim studijama [13-15]. U ovom istraživanju su analizirane samo cervikalna i srednja trećina kanala, dok je izostavljena apeksna trećina, koja bi zbog svoje kompleksnosti i mogućeg prisustva razmaznog sloja i posle irigacionih protokola mogla uticati na tumačenje dobijenih rezultata.

Neinstrumentisane oblasti zidova kanala je bilo teško uočiti pre irigacije sa NaOCl, koji je uklonio organske ostatke i prikazao kupolaste ili grebenaste kalcisferite. Na neinstrumentisanim površinama su nađene strukture koje su zbog svoje pozicije ukazivale na ostatke pulpnog tkiva, ili čak delove odontoblastičnih produžetaka, ali na njima nije bilo razmaznog sloja. U ovom istraživanju je korišćen 3% NaOCl, koji je kompletno uklonio organske ostatke. U studijama gde je kanal korena irigiran sa 0,5% NaOCl, površine dentinskog zida neinstrumentisanih oblasti nisu bile u potpunosti očišćene od organskih ostataka [23].

Prema nalazima većine studija, korišćenje NaOCl tokom instrumentacije je izuzetno važno jer ovaj irigans dobro rastvara organsko tkivo u kanalnom sistemu korena. Iako ima neadekvatan površinski napon i ne može da prodre do uskih i akcesornih kanala, NaOCl efikasno „čisti“ neinstrumentisane delove glavnog kanala, koji se sastoje od predentina, nekrotičnog pulpnog tkiva i bakterijskog biofilma [7, 24].

Posle irigacionih protokola IV (NaOCl i EDTA), V (NaOCl + EDTA i NaOCl kao završni irigans) i VI (NaOCl + EDTA i CHX kao završni irigans), na neinstrumentisanim površinama nađeni su manje ili više redukovani kalcisferiti, što je u skladu sa drugim istraživanjima, iako u nekim studijama posle identičnih protokola irigacije kalcisferiti nisu ni uočeni [11, 18].

U ovom istraživanju, posle irigacionog protokola V, gde je kao završni irigans korišćen NaOCl, došlo je do erozije intertubularnog i peritubularnog dentina i kod neinstrumentisanih i kod instrumentisanih polja. Ovo se može objasniti time što



NaOCl nije mogao da spreči demineralizujuće dejstvo EDTA na peritubularni i intertubularni dentin jer dovodi do veoma spore degradacije ovog helatora [25]. Pored toga, postoji interakcija između EDTA i NaOCl, koja se ogleda u naglom smanjenju količine slobodnog hlora odmah pri kontaktu ovih iriganasa, što može da ima za posledicu gubitak aktivnosti NaOCl i nemogućnost rastvaranja mekog tkiva unutar kanala [26]. U ovom istraživanju nije primećen ni organski debris posle primene ovog protokola, ali mnogi autori ne preporučuju NaOCl kao finalni irigans (posle EDTA) zbog moguće erozije dentina [25, 27].

Literaturni podaci ukazuju i na postojanje interakcije između iriganasa, koje se mogu ispoljiti međusobnom inaktivacijom, prebojavanjem dentina ili stvaranjem štetnih precipitata [28-30], zbog čega se preporučuje ispiranje kanala sa destilovanom (sterilnom) vodom između svakog irigansa i sušenje kanala pre uvođenja novog rastvora za irigaciju [26, 29, 30]. U protokolu ovog istraživanja su uvažene ove preporuke, kako bi se sprečile neželjene interakcije između iriganasa i pritom dobio adekvatan rezultat [11].

Posle irigacionog protokola VI (NaOCl + EDTA i CHX kao završni irigans) nije uočena erozija dentina. Prema podacima iz literature, pri kontaktu EDTA i CHX dolazi do neutralizacije anjonskog EDTA pomoću katjonskog CHX, zbog čega nema dalje redukcije dentina [30]. Pored toga, antimikrobni efekat

CHX (*enterococcus faecalis* i *Candida albicans*), kao i osobina supstantivnosti ovog irigansa (protrahirani efekat), opravdavaju njegovu upotrebu kao završnog irigansa u endodontskom tretmanu [24].

## ZAKLJUČAK

Uprkos ograničenjima karakterističnim za sva *in vitro* istraživanja, na osnovu dobijenih rezultata može se zaključiti sledeće:

- Morfologija neinstrumentisanih delova glavnog korenskog kanala je slična morfologiji onih delova kanala do kojih endodontski instrumenti ne mogu dopreti (suženja, bočni kanali, anastomoze, invaginacije zidova korena itd.).
- Prisustvo neinstrumentisanih površina kanala korena tokom endodontske instrumentacije je neizbežno zbog kompleksne morfologije kanala i ukazuje na važnost adekvatne primene hemijskih sredstava i dezinfekcije svih oblasti kanalnog sistema.
- Iako to nije bio primarni cilj istraživanja, najpovoljniji efekat irigacije (i kod instrumentisanih i kod neinstrumentisanih delova kanala) uočen je posle primene irigacionih protokola sa: NaOCl i EDTA, odnosno NaOCl, EDTA i CHX kao završnim irigansom.